PENDLY RAVI

16/03/2021 10:54:20

54 Years

Male

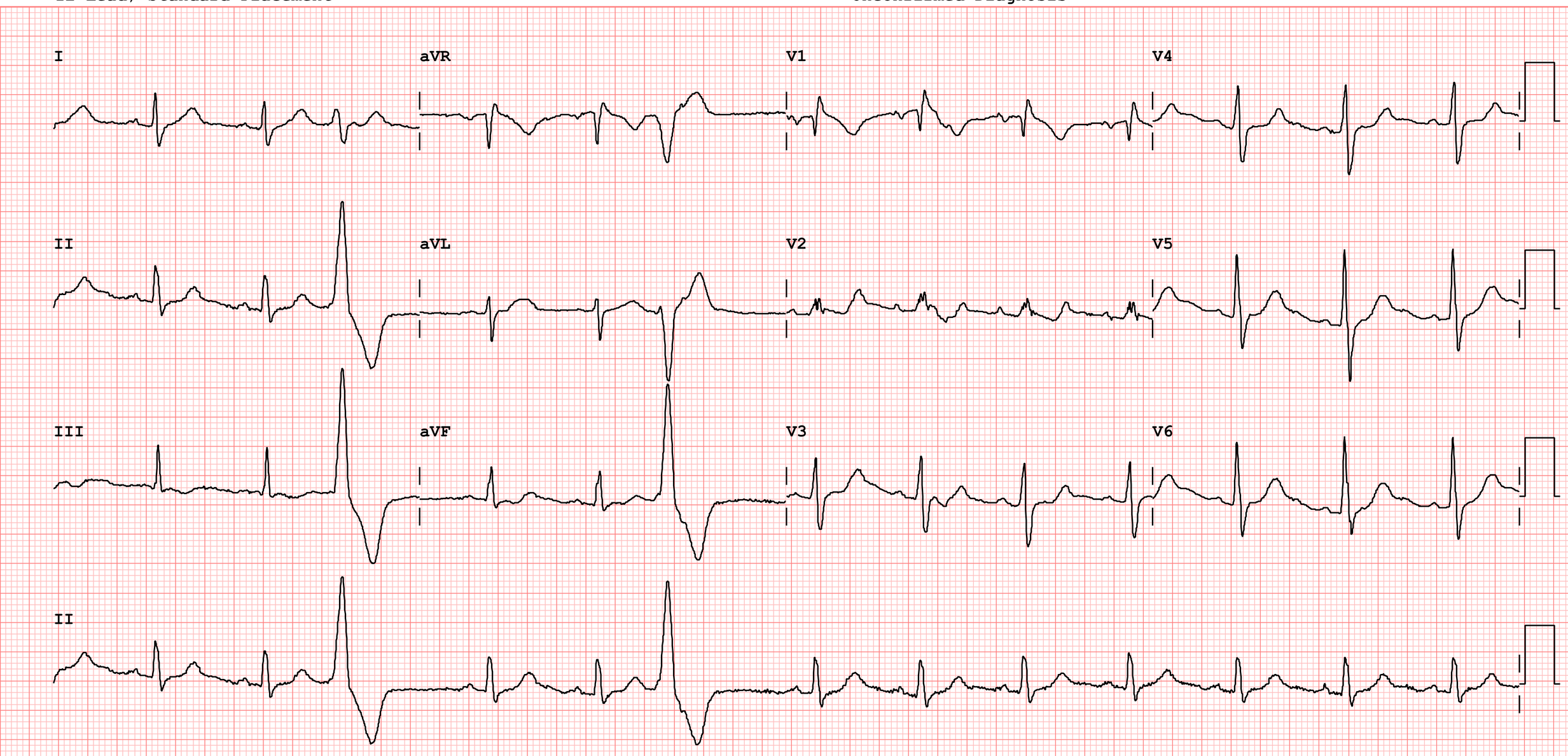
SRINIVASA HEART CENTRE,HNK,WGL.

Rate	82	. SINUS RHYTHM	normal P axis, V-rate 50- 99
RR	732	. VENTRICULAR TRIGEMINY	trigeminy string>6 w/ V complexes
PR	161	. PROBABLE LEFT ATRIAL ENLARGEMENT	P >50mS, <-0.10mV V1
QRSD	113	. INCOMPLETE RIGHT BUNDLE BRANCH BLOCK	QRSd >112, terminal axis(90,270)
QT	399		
QTcB	466		
QTcF	443		
--AXIS--			
P	51		
QRS	65		
T	11		

- ABNORMAL ECG -

12 Lead; Standard Placement

Unconfirmed Diagnosis



Device:

Speed: 25 mm/sec

Limb: 10 mm/mV

Chest: 10.0 mm/mV

F 60~ 0.15-150 Hz

100B CL

P?